

PennHIP Report

Referring Veterinarian: Dr Ronda Clark
Email: capstonecairns@yahoo.com

Clinic Name: Cooper Veterinary Clinic
Clinic Address: 12105 S. Indiana
Lubbock, TX 79423
Phone: (806) 687-0687
Fax: (806) 687-3439

Patient Information

Client: Austin, Rylee
Patient Name: Roxee
Reg. Name: Roxee
PennHIP Num: 177677
Species: Canine
Date of Birth: 06 Feb 2021
Sex: Female
Date of Study: 15 Aug 2022
Date of Report: 15 Aug 2022

Tattoo Num:
Patient ID: 16456-Austin
Registration Num: WS71513316
Microchip Num: 981020041682531
Breed: BERNESE MOUNTAIN DOG
Age: 18 months
Weight: 85 lbs/38.6 kgs
Date Submitted: 15 Aug 2022

Findings

Distraction Index (DI): Right DI = 0.30, Left DI = 0.44.

Osteoarthritis (OA): **No radiographic evidence of OA for either hip.**

Cavitation/Other Findings: No cavitation present.

Interpretation

Distraction Index (DI): The laxity ranking is based on the hip with the greater laxity (larger DI). In this case the DI used is 0.44.

OA Risk Category: The DI is between 0.31 and 0.49. This patient is at mild risk for hip OA.

Distraction Index Chart:



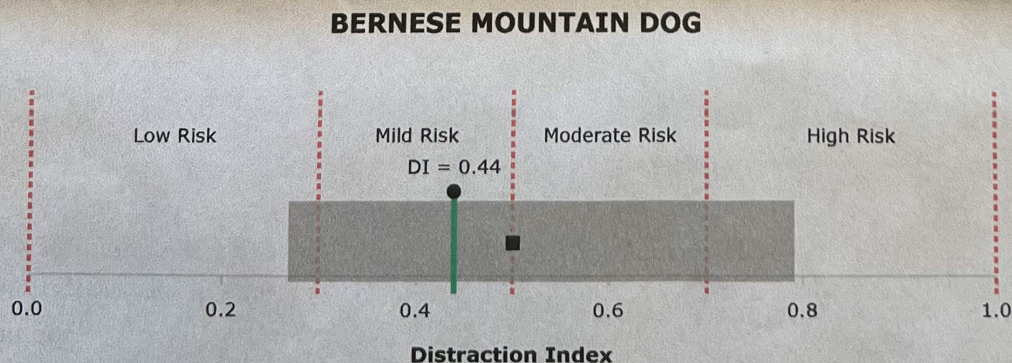

BREED STATISTICS: This interpretation is based on a cross-section of 3946 canine patients of the BERNESE MOUNTAIN DOG breed in the AIS PennHIP database. The gray strip represents the central 90% range of DIs (0.27 - 0.79) for the breed. The breed average DI is 0.50 (solid square). The patient DI is the solid circle (0.44).